# Apical hypertrophic cardiomyopathy Yamaguchi syndrome

Nathalia Buitrago-Gómez, Álvaro Herrera-Escandón, Alberto Negrete-Salcedo, Carmen Quiñónez-Calvache • Cali (Colombia)

DOI: https://doi.org/10.36104/amc.2021.2082

# Abstract

**Introduction**: apical hypertrophic cardiomyopathy (HCM) accounts for 15% of patients with HCM in Japan. However, in our country it is a rare diagnosis. In this entity, the apex is almost exclusively affected, most commonly in the left ventricle. It is diagnosed by finding apical thickening greater than 15 mm or a ratio of left ventricular apical to basal wall thickness  $\geq$ 1.3-1.5. It is treated symptomatically with beta blockers and automatic defibrillator implantation for primary prevention of sudden death.

**Case presentation:** a 59-year-old patient in whom apical HCM, or Yamaguchi syndrome, was found incidentally.

Conclusion: apical HCM is a rare entity, in many cases asymptomatic. Its prompt diagnosis allows early treatment and prevents cardiovascular outcomes, including fatal ones. (Acta Med Colomb 2021; 46. DOI: https://doi.org/10.36104/amc.2021.2082).

 ${\bf Keywords:}\ hypertrophic\ cardiomyopathy,\ electrocardiography$ 

Dr. Nathalia Buitrago-Gómez: Residente de Medicina Interna Universidad Libre: Dr. Álvaro Herrera-Escandón: Internista, Cardiólogo, Profesor Asistente Departamento de Medicina Interna, Universidad del Valle, DIME Clínica Neurocardiovascular; Dr. Alberto Negrete-Salcedo: Internista, Cardiólogo. Profesor Asistente Departamento de Medicina Interna, Universidad del Valle, DIME Clínica Neurocardiovascular. Cardiólogo Electrofisiólogo Clínica Imbanaco; Dra. Carmen Quiñónez-Calvache: Médica General Clínica Imbanaco. Cali (Colombia). Correspondencia: Dra. Nathalia Buitrago-Gómez, Cali (Colombia) E- Mail: natybugo@gmail.com Received: 6/I/2021 Accepted: 6/IV/2021

## Introduction

Hypertrophic cardiomyopathy is the most common cause of hereditary cardiomyopathy, affecting one in 500 people (1). Hypertrophic cardiomyopathy may involve the whole heart or just the basal, mid-ventricular or the apical segments of both ventricles. The apical type is rare, usually involving the left ventricle and rarely the right ventricle or both (2). It was initially described in Japan in 1976, and is characterized by an "ace of spades" configuration of the left ventricle at end-diastole on ventriculography (3). Historically, it was thought that this condition was restricted to the Japanese population, where it is most prevalent. Out of all the patients with hypertrophic cardiomyopathy in Japan, the incidence of the apical variant was 15%, while in the United States it is 3% (2).

It has a heterogenous clinical presentation and the electrocardiographic finding of a giant T-wave inversion has been reported as the typical manifestation of this disease. Its diagnosis by imaging using echocardiography may be limited in apical assessment. Therefore, cardiac magnetic resonance (MR) has become the non-invasive alternative of choice, replacing ventriculography which was considered the diagnostic gold standard (4). The objective of this case report is to describe a rare variant of a genetic disease with potential cardiovascular morbidity and mortality.

#### Case report

A 59-year-old male patient with no significant medical history or family history of sudden death or evident cardio-

vascular disease was incidentally examined clinically and electrocardiographically (he consulted after accidentally falling from a chair, sustaining a soft tissue chest injury). He occasionally had short episodes of palpitations without syncope, was in NYHA functional class I, and had no heart disease symptoms.

A resting electrocardiogram revealed a ventricular repolarization disorder with deep T-wave inversion on V2 and V3, a normal corrected QT and left ventricular hypertrophy (Figures 1 and 2).

A 24-hour Holter test was performed due to palpitations, with evidence of frequent premature atrial complexes and nonsustained atrial tachycardia.

The findings of the resting echocardiogram indicated left ventricular (LV) apical hypertrophy, which pointed toward the baseline electrocardiographic findings (apical hypertrophic cardiomyopathy). The noninvasive coronary ischemia study (exercise stress echocardiogram) was negative for inducible ischemia during exercise and the patient did not have increased gradients in the LV outflow tract.

A cardiac MR (Figure 3) confirmed asymmetric apical hypertrophy, with a diastolic apical wall thickness of 17 mm and an apical wall/posterior wall thickness ratio of 1.54, with preserved segmental dynamics and global systolic function. No obstructive gradients were found in the left ventricle.

Hypertrophic cardiomyopathy studies were performed, ruling out arterial hypertension, and screening for Fabry disease was negative. Symptomatic treatment with beta blockers was proposed for his palpitations and frequent atrial extrasystoles.

Given the lack of family history of sudden cardiac death and the low (2.5%) risk of sudden death calculated using the SCD HM scale, he was not considered to be a candidate for an implantable automatic defibrillator. The patient is currently asymptomatic, with a negative study for HCM in first-degree relatives.

#### Discussion

This case illustrates the silent character of certain diseases which may have significant morbidity and mortality if early intervention is not prescribed. Apical hypertrophic cardiomyopathy as a variant of the sarcomere mutation, known as Yamaguchi syndrome, is a rare morphological variant in which there is no left ventricular outflow tract obstruction, but rather midventricular obstruction (5). In our case, the disease finding was incidental and was diagnosed at the age of 59. Most patients present with symptoms in their fourth decade of life, with a mean age at presentation around 41.4  $\pm$  15 years, and it is more common in males (2). Our patient was diagnosed at an older age than that reported in the literature since he was asymptomatic, and although he occasionally experienced palpitations, they were mild and were never studied.

Overall, more than half the patients are asymptomatic, as was the case with our patient's diagnosis. However, those who have symptoms may debut with chest pain, palpitations, heart failure symptoms, dyspnea, atrial fibrillation or syncope (5). Clinical suspicion begins with a baseline electrocardiogram. The typical electrocardiographic characteristics are ventricular hypertrophy, giant inverse T-waves ( $\geq 10$  mm), ST depression and inverse U waves on DII, III and aVF, V4-V6, and prolonged QTc. In the current case, these findings are compatible with the diagnosis. The most common findings are the classic deep T-wave inversion in the precordial leads in up to 93% of patients and close to 65% of these have left ventricular hypertrophy. Giant inverse T-waves have been reported in 47% of patients with this condition (5). How-

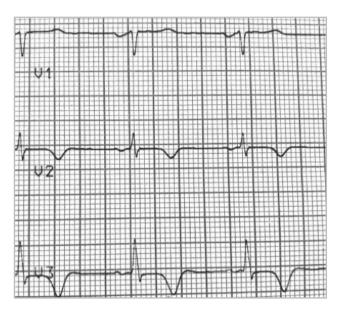

Figure 1. Baseline electrocardiogram showing an inverse T-wave on V2-V3 after the trauma

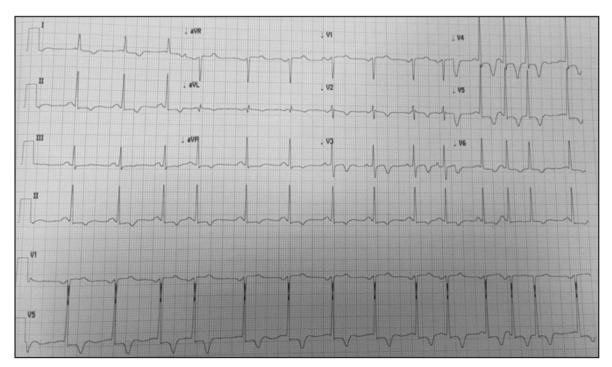

Figure 2. Signs of left ventricular hypertrophy with altered repolarization and inverse T in the precordial leads. Supraventricular extrasystole and doublet.

ever, it has been reported that giant inverse T-waves are not always seen in this entity, as these, as well as ST segment depression may vary over time (6).

The diagnosis depends on detecting localized apical hypertrophy through imaging, and echocardiography has been the first-line choice for this. However, it has limitations in correctly viewing the apex and its hypertrophy, and therefore this can be missed. These limitations are overcome with a cardiac MR, even in cases where they were missed on echocardiography (7). The diagnostic criteria on resonance imaging are: apical wall thickness greater than 15 mm and/or a left ventricular apical: basal wall thickness ratio  $\geq 1.3$ -1.5 (8).

Hypertrophic cardiomyopathy is a diagnosis of exclusion, and therefore secondary causes of left ventricular hypertrophy, such as arterial hypertension, valvular or subvalvular aortic stenosis and infiltrative cardiomyopathy must be ruled out. Screening was done for Fabry disease, which has an estimated prevalence of 0.5-1% in hypertrophic cardiomyopathy, and although symmetric and concentric left ventricular hypertrophy is the most typical pattern in this disease, other variants such as apical hypertrophy have also been reported (9). Other patterns of diseases such as amyloidosis or hemochromatosis were not suggested by imaging or MR, and therefore were not investigated.

With regard to treatment, in hypertrophic cardiomyopathy, regardless of symptoms, an optimized lifestyle is recommended, especially related to education on low-intensity aerobic activities (10).

Excessive alcohol consumption, the use of psychoactive substances, dehydration and extreme temperatures should be avoided, as they may trigger syncope or arrhythmias. Initial treatment consists of beta blockers to decrease the heart rate and reduce the obstructive gradient in the left ventricular outflow tract. Myectomy or alcohol septal ablation have been used to alleviate left ventricular outflow tract obstruction, but with limited evidence in the apical variant (5).

Sudden cardiac death is less likely to occur in patients with isolated apical hypertrophic cardiomyopathy, and overall cardiovascular morbidity is lower compared with other hypertrophic cardiomyopathy phenotypes. However, around 25% of people may develop significant late-onset morbidity including heart failure, chest pain, apical fibrosis, the formation of apical aneurysms, cerebrovascular accidents, atrial fibrillation and ventricular tachycardia (11). In Japan, apical HCM appears to be more benign than in Western countries, which tend to have complications like atrial fibrillation and acute myocardial infarction during long-term follow up (7).

The clinical practice guideline and clinical trials support the use of implantable cardioverter-defibrillators (ICDs) for primary prevention of sudden death (SD) in the following cases: 1) a family history of sudden cardiac death, 2) unexplained syncope, 3) asymptomatic nonsustained ventricular tachycardia, 4) abnormal blood pressure response to exercise, and 5) left ventricular wall thickness greater than

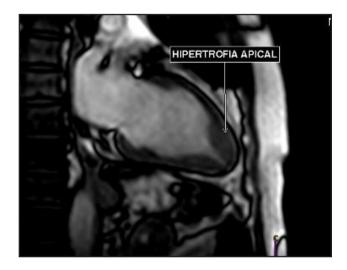

Figure 3. Cardiac MR with typical apical hypertrophic cardiomyopathy changes.

30 mm. However, other potential risk factors have been identified, such as left ventricular outflow tract obstruction, extensive late gadolinium enhancement (myocardial fibrosis), apical aneurysm, genetic/multiple mutations, and left ventricular wall thickness between 25-30 mm (12).

Risk stratification can be done using the HCM risk-SCD calculator (13) which incorporates age, the extent of left ventricular hypertrophy, the size of the left atrium, the left ventricular outflow tract gradient, family history of sudden cardiac death, nonsustained ventricular tachycardia, and unexplained syncope to predict the five-year risk of sudden cardiac death (1). This calculator helps determine the need for defibrillator implantation for primary prevention in patients with no red flags. The following decisions are then recommended according to the risk score (12):

- For scores greater than 6%, defibrillator implantation should be considered (NE a COR).
- Score from 4-6% (may be considered).
- Score less than 4%, not usually indicated.

Finally, after being assessed, our patient had a score of 2.5%, not requiring ICD implantation at this time. It should be noted that there are no trials or predictive models to date to guide this aspect specifically in apical HCM. Although the previous scale is based on HCM with different morphological subtypes, it has been thought that it may underestimate the risk in this specific entity, and therefore other factors should be considered (14).

Family screening was negative, which concurs with what has been described in the most recent literature in which few patients reported a positive family history compared with classic HCM, which suggests potential differences in screening and the presence of other etiological factors (14).

Although access to both family and etiological screening for hypertrophic cardiomyopathy tends to be limited in Colombia, in our case, the healthcare entity's process was prompt. However, this highlights an opportunity for improving our country's public health policies in this field to foster diagnosis and timely treatment and to also include a study of this entity to better understand its behavior locally, as even in the current literature it is considered to be the least understood variant (14).

# Conclusions

Yamaguchi syndrome is a rare variant of hypertrophic cardiomyopathy in Western countries. It poses a diagnostic, etiologic, prognostic and treatment challenge compared with the other better known, studied and understood HCM variants. Therefore, more research is needed in this field, especially in Western countries where its complications tend to be greater. Primary prevention of sudden death should be considered, just as in the other hypertrophic cardiomyopathies, searching for red flags and calculating risk, along with symptomatic relief of LV obstruction.

## References

- Geske JB, Ommen SR, Gersh BJ. Hypertrophic Cardiomyopathy: Clinical Update. JACC Hear Fail. 2018;6(5):364–75.
- 2. Yusuf SW, Bathina JD, Banchs J, Mouhayar EN, Daher IN. Apical hypertrophic cardiomyopathy. World J Cardiol. 2011;3(7):256–9.
- Abugroun A, Ahmed F, Vilchez D, Turaga L. Apical hypertrophic cardiomyopathy: A case report. Kardiol Pol. 2017;8(5):265–8.
- 4. Guzmán MM, Ruth N, Cruz C, Mendieta CP, Mogo CC, López M, et al.

Cardiomiopatía hipertrófica apical : Diagnóstico con resonancia magnética cardiovascular. Rev Invest Med Sur Mex. 2008;15(4):297-301.

- Mirabbasi SA, Khalighi K, Mukkamala S, Kodali A. A rare case of apical hypertrophic cardiomyopathy (AHCM). J Community Hosp Intern Med Perspect [Internet]. 2017;7(2):122–5. Available from: https://doi.org/10.1080/20009666.2 017.1324238
- Madias JE. Electrocardiogram in apical hypertrophic cardiomyopathy with a speculation as to the mechanism of its features. Netherlands Hear J. 2013;21(6):268–71.
- Moon JCC, Fisher NG, McKenna WJ, Pennell DJ. Detection of apical hypertrophic cardiomyopathy by cardiovascular magnetic resonance in patients with non-diagnostic echocardiography. Heart. 2004;90(6):645–9.
- Noureldin RA, Liu S, Nacif MS, Judge DP, Halushka MK, Abraham TP, et al. The diagnosis of hypertrophic cardiomyopathy by cardiovascular magnetic resonance. J Cardiovasc Magn Reson [Internet]. 2012;14(1):17. Available from: http://www.jcmr-online.com/content/14/1/17
- Caetano F, Botelho A, Mota P, Silva J, Marques AL. Fabry disease presenting as apical left ventricular hypertrophy in a patient carrying the missense mutation R118C. Rev Port Cardiol [Internet]. 2014;33(3):183.e1-183.e5. Available from: http://dx.doi.org/10.1016/j.repc.2013.11.005
- Ommen SR, Mital S, Burke MA, Day SM, Deswal A, Elliott P, et al. 2020 AHA/ ACC Guideline for the Diagnosis and Treatment of Patients With Hypertrophic Cardiomyopathy: Executive Summary. Circulation. 2020;533–57.
- 11. Stainback R. Apical hypertrophic cardiomyopathy. Tex Hear Inst J. 2012;39(5):747-9.
- Weissler-Snir A, Adler A, Williams L, Gruner C, Rakowski H. Prevention of sudden death in hypertrophic cardiomyopathy: Bridging the gaps in knowledge. Eur Heart J. 2017;38(22):1728–37.
- Choi YJ, Kim HK, Lee SC, Park JB, Moon I, Park J, et al. Validation of the hypertrophic cardiomyopathy risk-sudden cardiac death calculator in the Asians. Heart. 2019;1–6.
- 14. Hughes RK, Knott KD, Malcolmson J, Augusto JB, Mohiddin SA, Kellman P, et al. Apical Hypertrophic Cardiomyopathy: The Variant Less Known. J Am Heart Assoc. 2020;9(5):e015294.

